Clinical Anatomy of the Thyroid Gland

External carotid artery

Superior thyroid artery

Superior thyroid vein

25 October 2011

Handout download:

http://www.oucom.ohiou.edu/dbms-witmer/gs-rpac.htm

Middle thyroid vein

Lawrence M. Witmer, PhD
Professor of Anatomy

Department of Biomedical Sciences
Heritage College of Osteopathic Medicine
Ohio University, Athens, Ohio 45701
witmerL@ohio.edu



Hyoid bone

Trachea

Superior

Vena cavo

Left innominate

Vagus nerve

CENTERS FOR OSTEOPATHIC RESEARCH AND EDUCATION

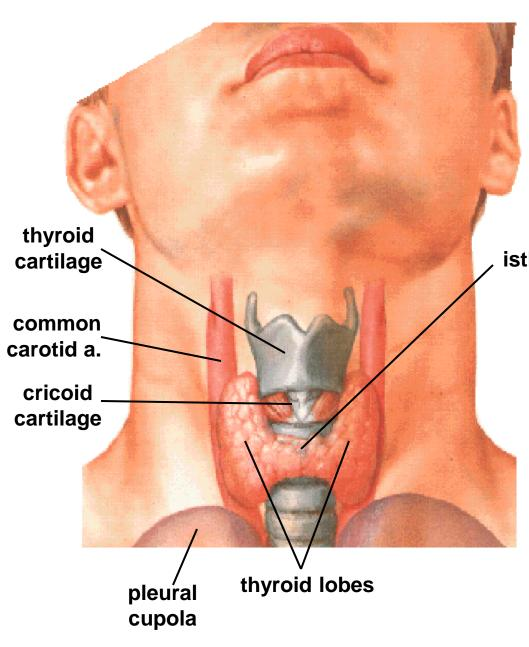

From Netter's Atlas

Anatomical Overview

- Right & left lobes connected by an isthmus
- Occasional pyramidal lobe
- Levator glandulae thyroideae
- Slightly larger in women; may enlarge during menstruation & pregnancy
- Extends from oblique line on isthmus thyroid cartilage down to 4th or 5th tracheal ring
 - Attaches to cricoid cartilage via suspensory ligament

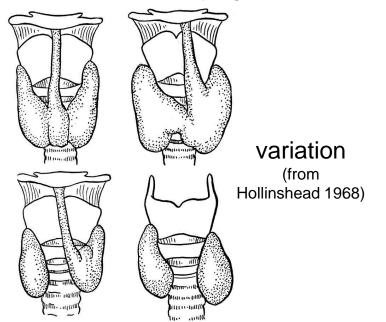

Case Presentation

A 32-year-old woman presents with a swelling on the anterior part of her neck. She also reports that her breathing is sometimes affected by the swelling. On examination, a single, firm, rounded mass can be felt on the left side of the laryngotracheal region. It moves up and down with swallowing. Ultrasound reveals a solid nodule in the left lobe of her thyroid gland. A needle biopsy subsequently indicates that malignant changes have taken place in the cells.

Preliminary Diagnosis:

Tumor of the left lobe of the thyroid

- 1. Why does the mass move up and down on swallowing?
- 2. What can explain the difficulty breathing?
- 3. What structures would be endangered by subtotal or total thyroidectomy?
- 4. Why is the nature of the patient's voice of interest postoperatively?

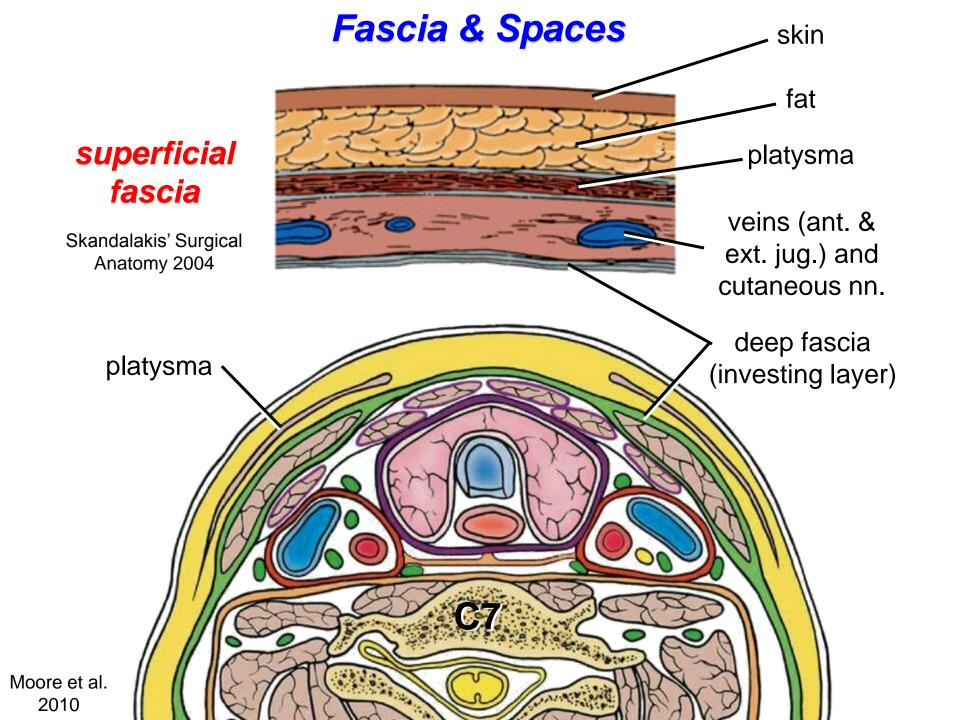

Fascia & Spaces

Deep Fascia

- 1. investing fascia
- 2. pretracheal fascia

- 3. prevertebral fascia
- 4. carotid sheath

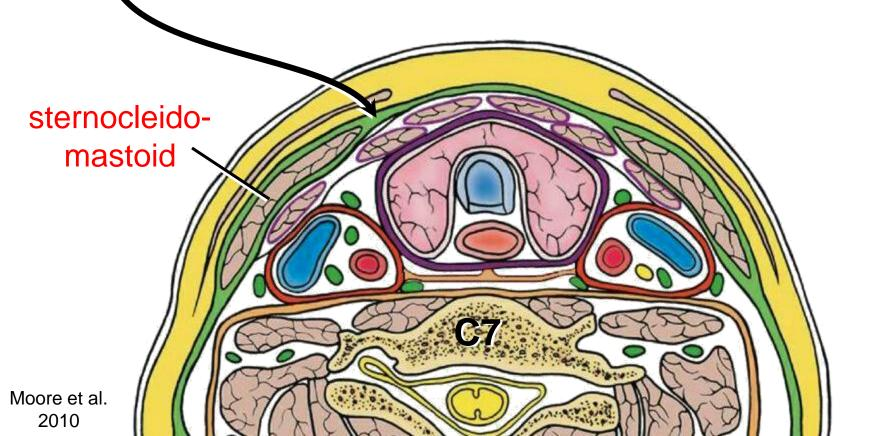

Fascia & Spaces

Deep Fascia

- 1. investing fascia
- 2. pretracheal fascia

- 3. prevertebral fascia
- 4. carotid sheath

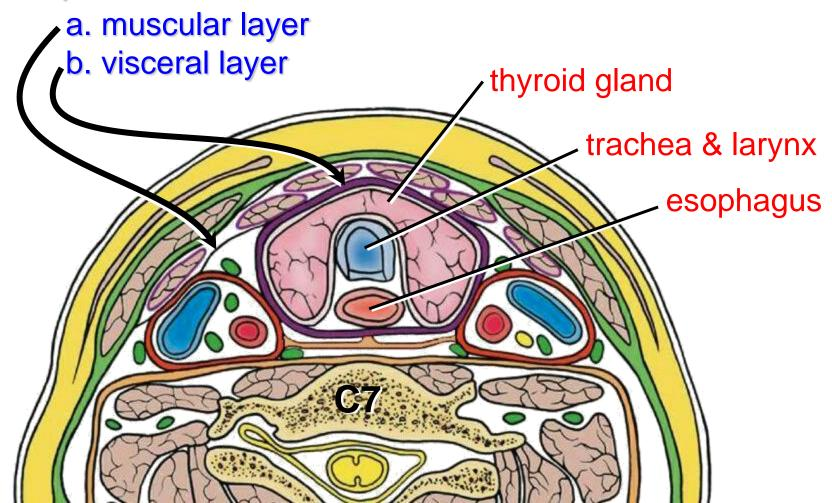

Moore et al. 2010

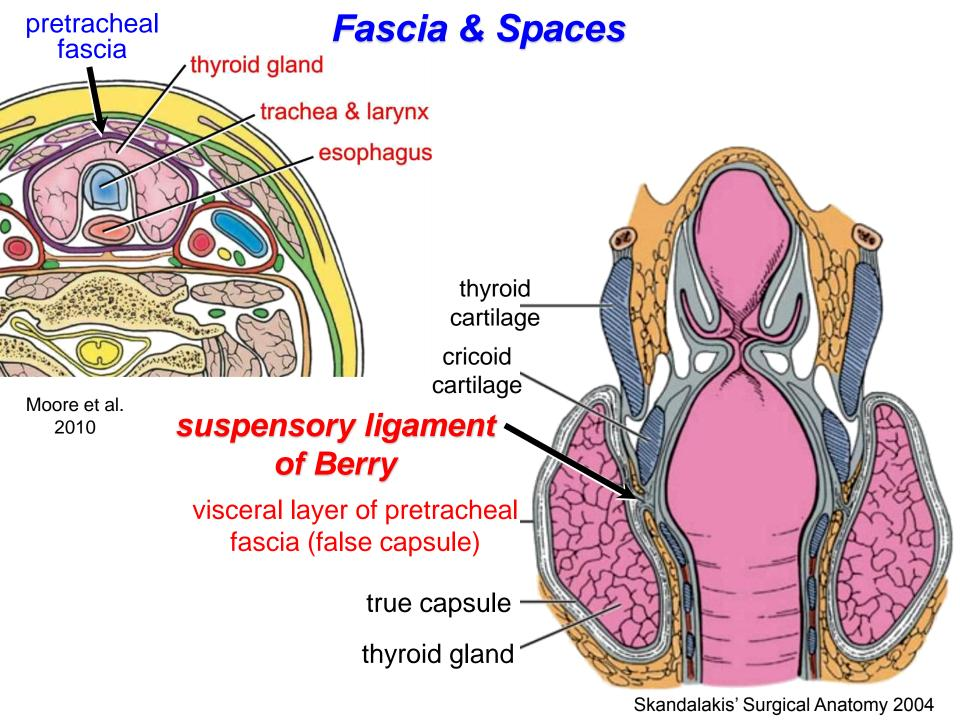

Fascia & Spaces

Deep Fascia

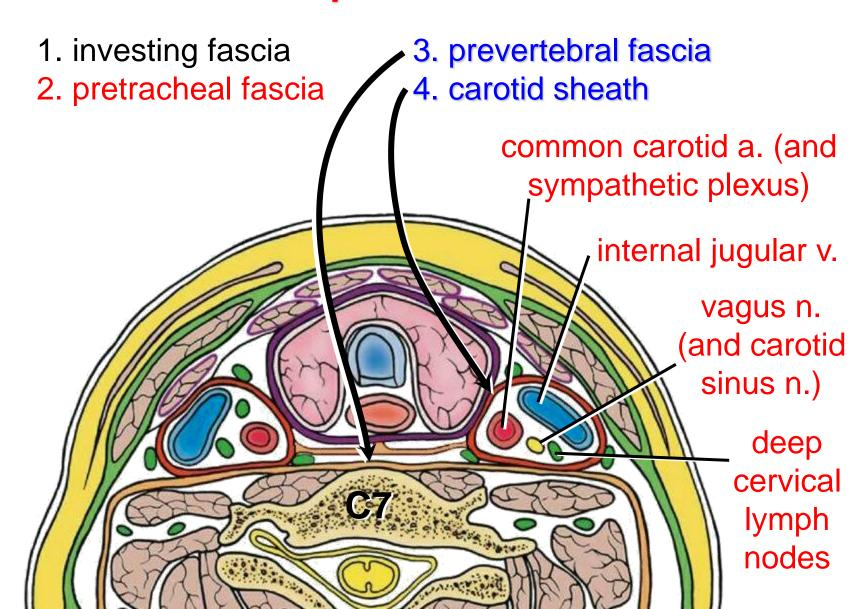

Moore et al. 2010

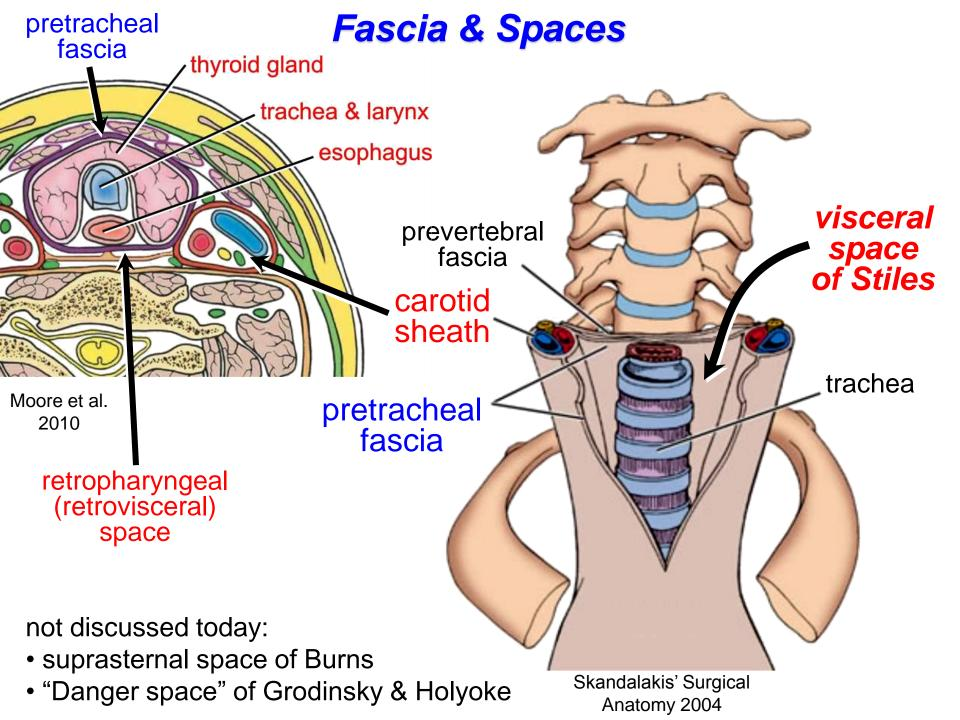

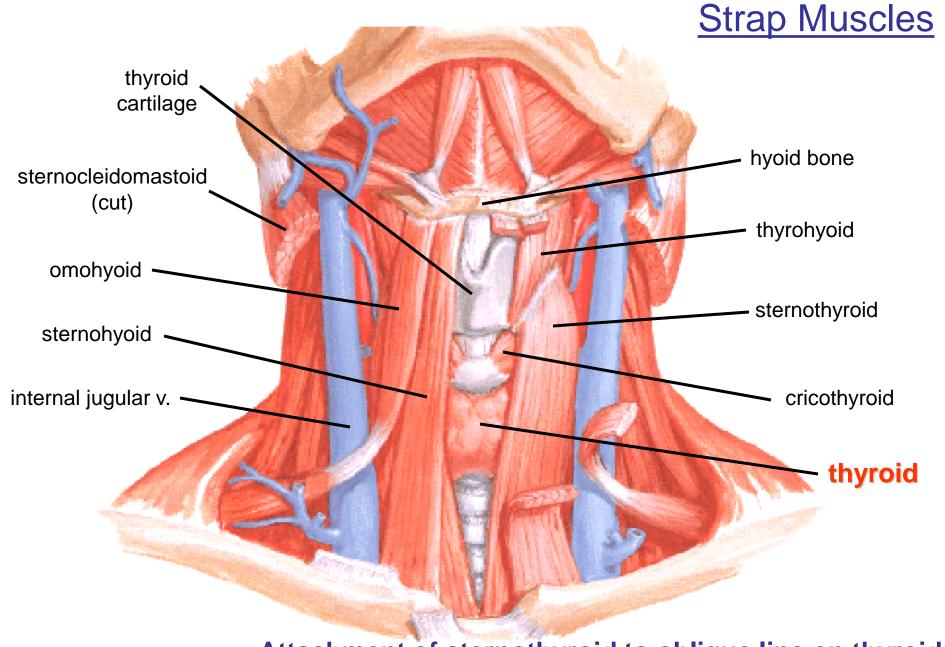

From Netter's Atlas

Attachment of sternothyroid to oblique line on thyroid cartilage prevents superior expansion of thyroid

1. Why does the mass move up and down on swallowing?

- 2. What can explain the difficulty breathing?
- 3. What structures would be endangered by subtotal or total thyroidectomy?
- 4. Why is the nature of the patient's voice of interest postoperatively?

normal strap muscles trachea C7 esophagus

Thyroid ()

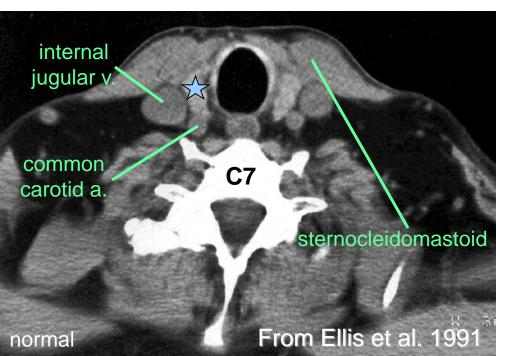

Thyroid CT

Compression and displacement of trachea by thyroid tumor

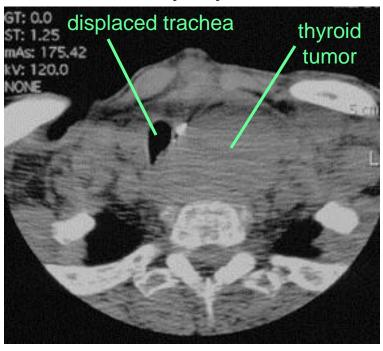

From web reference 1

- 1. Why does the mass move up and down on swallowing?
- 2. What can explain the difficulty breathing?
- 3. What structures would be endangered by subtotal or total thyroidectomy?
- 4. Why is the nature of the patient's voice of interest postoperatively?

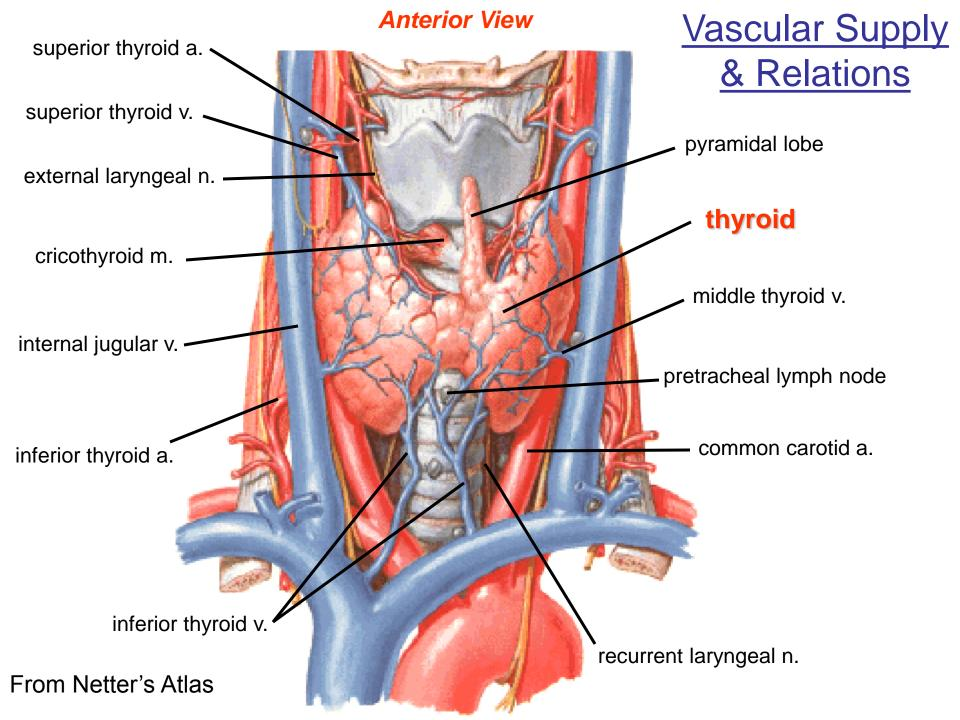

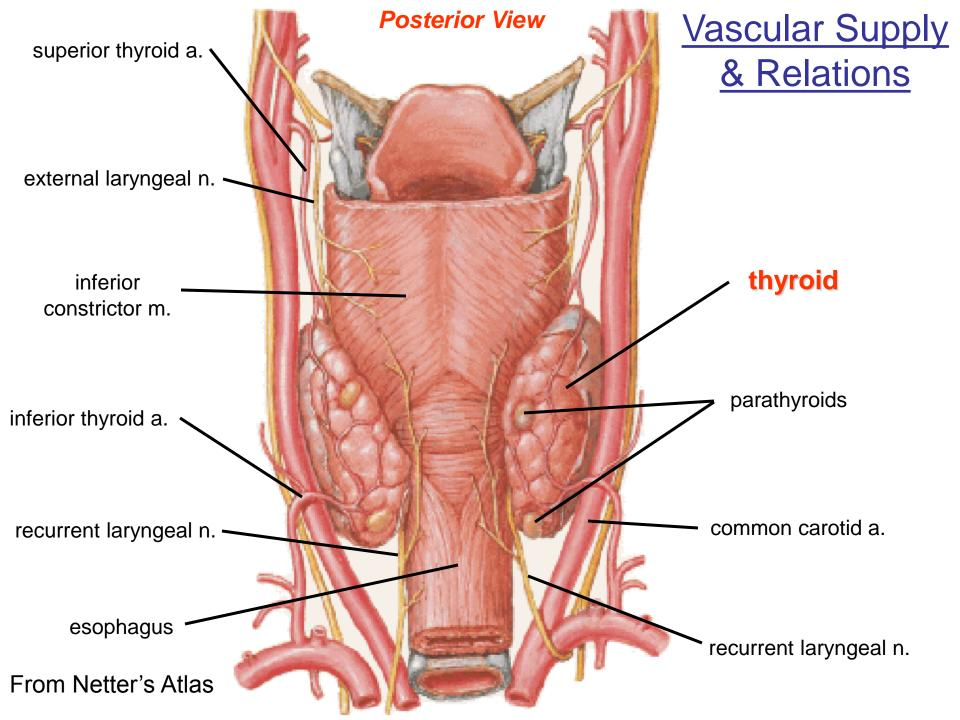

- 1. Why does the mass move up and down on swallowing?
- 2. What can explain the difficulty breathing?
- 3. What structures would be endangered by subtotal or total thyroidectomy?
- 4. Why is the nature of the patient's voice of interest postoperatively?

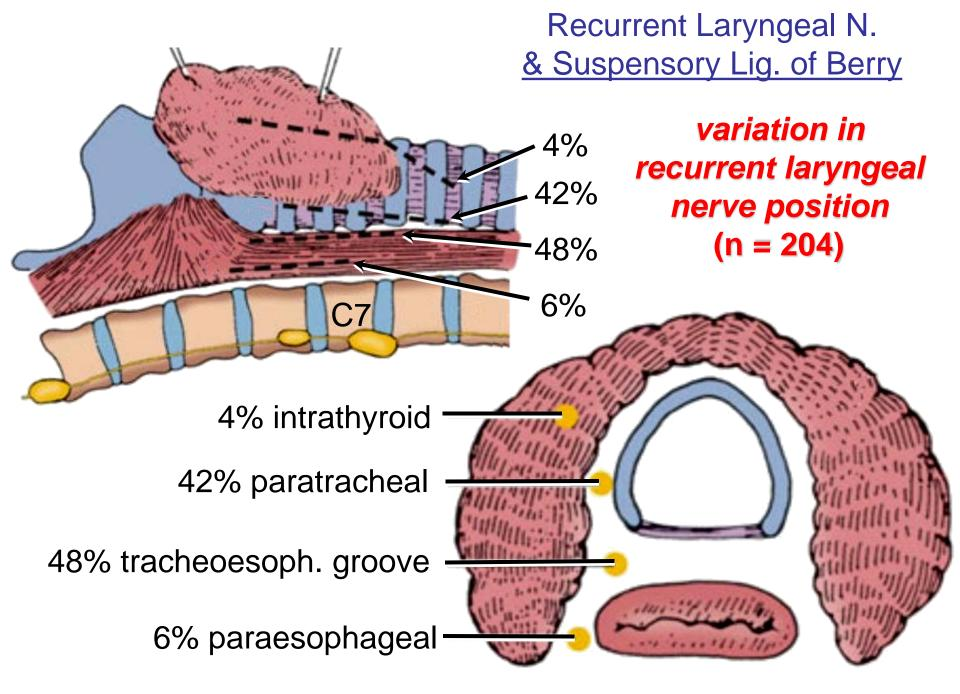

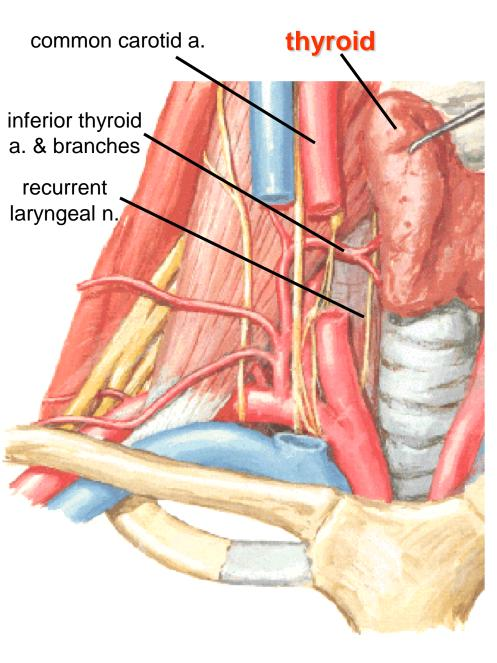

Recurrent Laryngeal N. & Suspensory Lig. of Berry

Variation in relationship of recurrent laryngeal n. to inferior thyroid a.

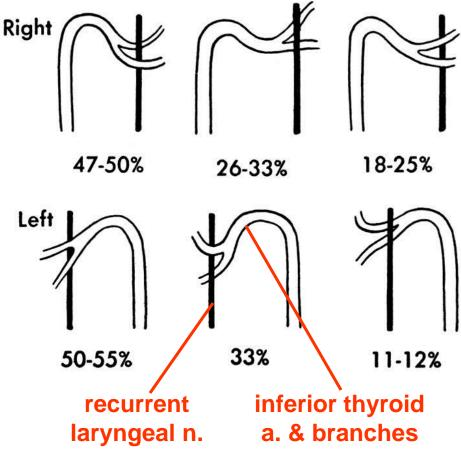

From Netter's Atlas

(from Hollinshead 1968)

superior thyroid thyroid a. & v. (cut) parathyroids inferior thyroid recurrent a. & branches laryngeal n.

Recurrent Laryngeal N. & Suspensory Lig. of Berry

Variation in relationship of recurrent laryngeal n. to suspensory lig.

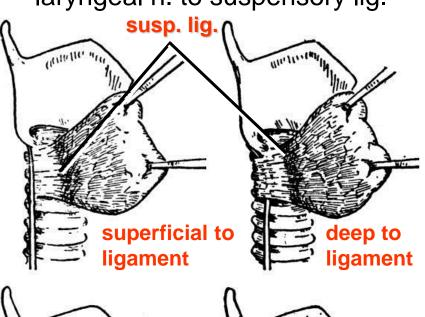

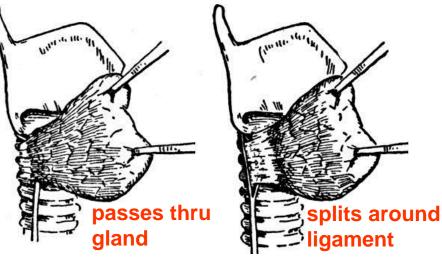

(from Hollinshead 1968)

From Netter's Atlas

suspensory ligament thyroid of Berry recurrent inferior thyroid a trachea laryngeal n. From Sasou et al. 1998

Recurrent Laryngeal N. & Suspensory Lig. of Berry

Variation in relationship of recurrent laryngeal n. to suspensory lig.

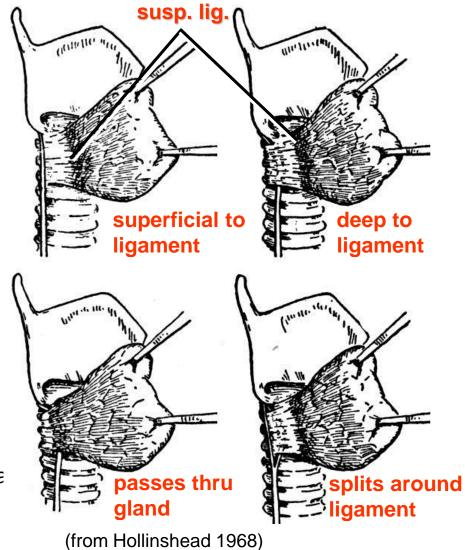

Case Presentation

A 43-year-old male presents with a swelling in the front of his neck. He first noticed it 9 months ago and it has steadily grown. The lump lies near the midline and moves on swallowing. On palpation, it is firm and lays anterior to the thyroid cartilage. The mass is smooth, non-pulsatile, and non-fluctuant. The dorsum of the tongue was inspected but no thyroid tissue was observed. Ultrasound showed the mass to be cystic and separate from the thyroid gland.

Preliminary
Diagnosis:
Thyroglossal Cyst

- cyst
- thyroid cartilage

From Moore & Persaud 2003

- 1. What is the embryonic derivation of a thyroglossal cyst?
- 2. Why did the mass move upwards on swallowing?
- 3. Why did the surgeon look for thyroid tissue on the tongue?

Thyroid Development

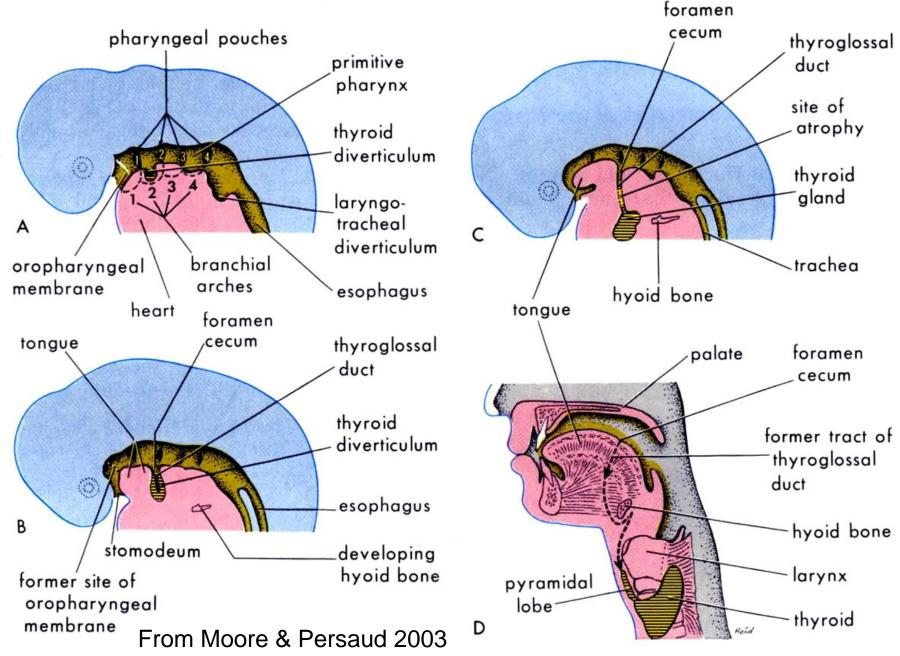

Thyroid Development

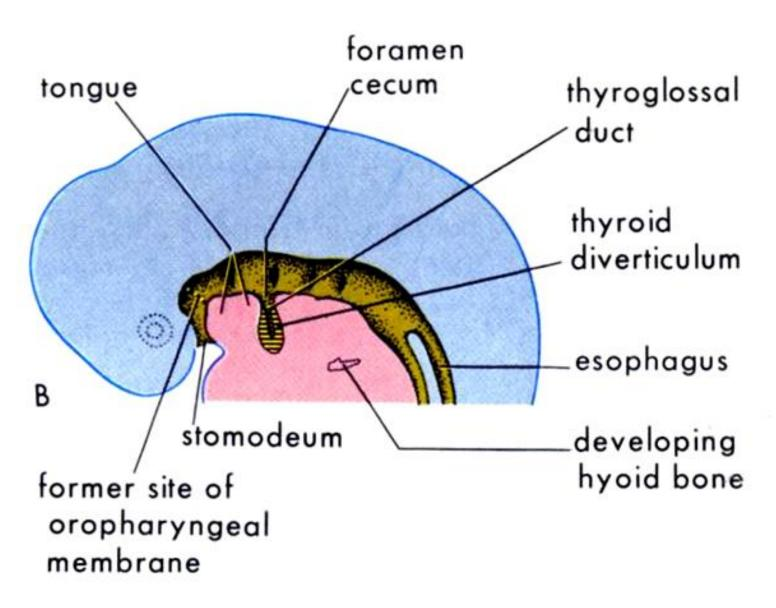

From Moore & Persaud 2003

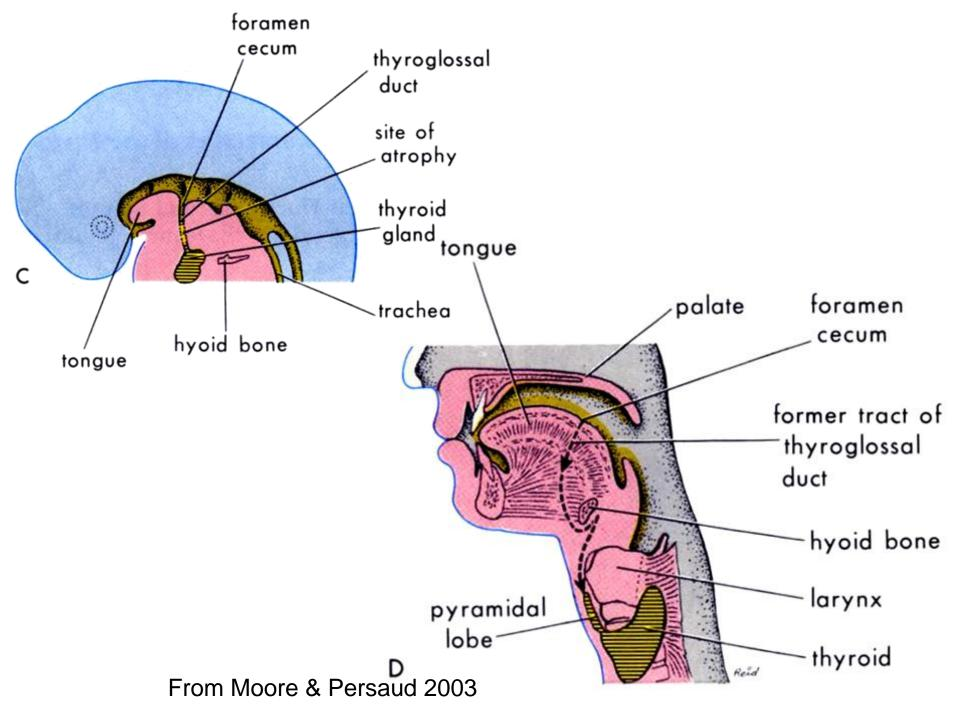

- 1. What is the embryonic derivation of a thyroglossal cyst?
- 2. Why did the mass move upwards on swallowing?
- 3. Why did the surgeon look for thyroid tissue on the tongue?

Thyroid Development

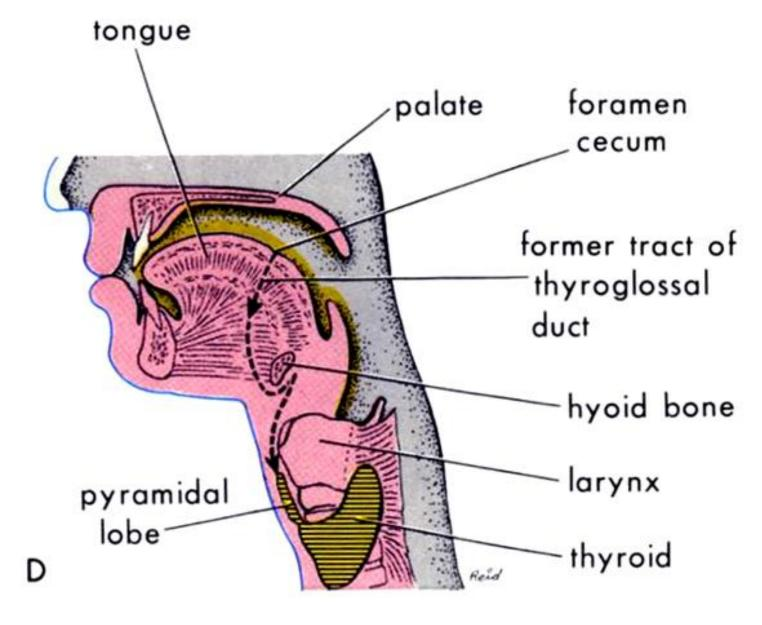

From Moore & Persaud 2003

- 1. What is the embryonic derivation of a thyroglossal cyst?
- 2. Why did the mass move upwards on swallowing?
- 3. Why did the surgeon look for thyroid tissue on the tongue?

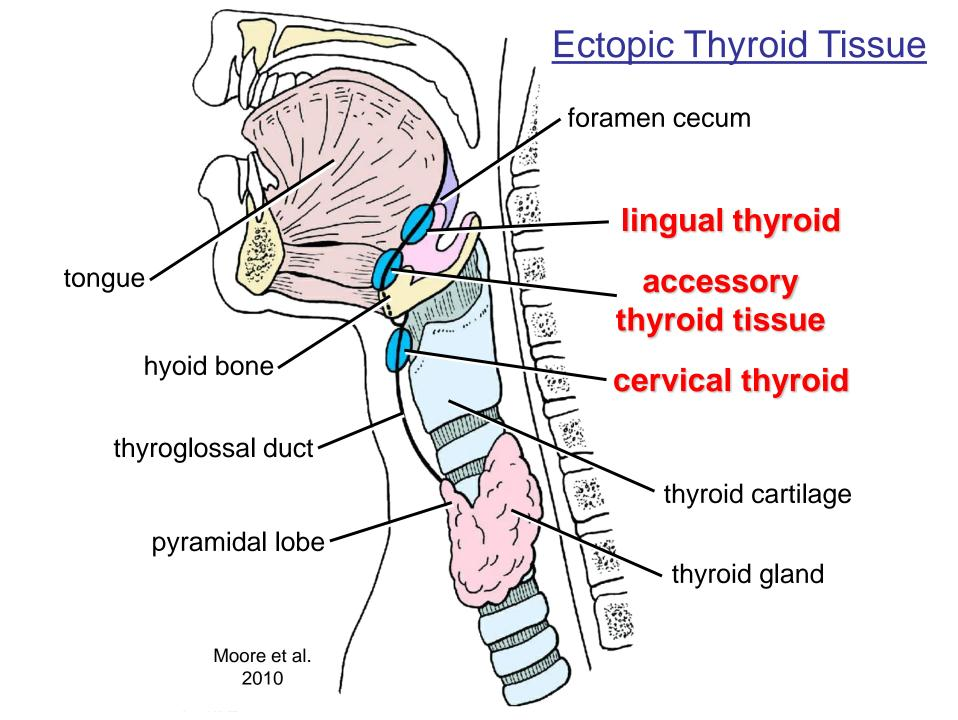

Possible Locations of Thyroglossal Duct Cysts

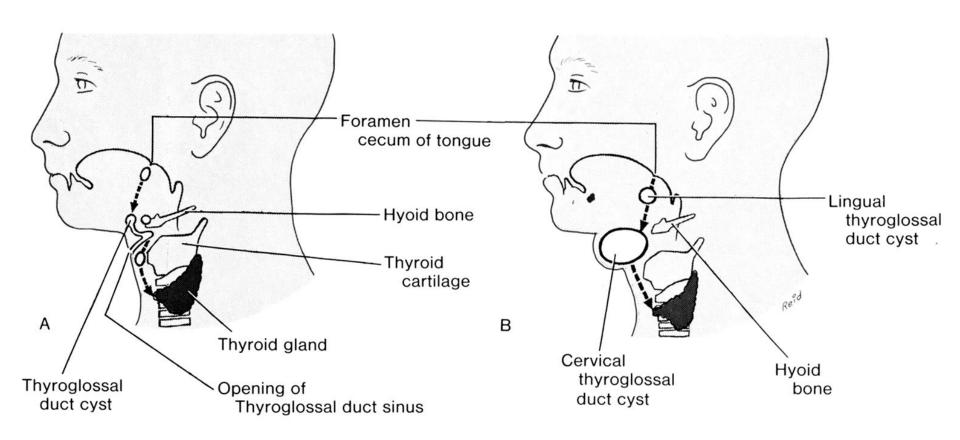

References

Print

- Ellis, H., B. Logan, and A. Dixon. 1993. Human Cross-Sectional Anatomy: Atlas of Body Sections and CT Images. Butterworth-Heinemann, London.
- Hollinshead, W. H. 1968. Anatomy for Surgeons: Volume 1. The Head and Neck, Second Edition. Harper & Row, New York.
- Moore, K. L., A. F. Dalley, and A M. R. Agur. 2010. *Clinically Oriented Anatomy, 6th Ed.* Lippincott, Williams & Wilkins, Baltimore.
- Moore, K. L. and T. V. N. Persaud. 2003. The Developing Human: Clinically Oriented Embryology. Saunders, Philadelphia.
- Netter, F. H. 1987. The CIBA Collection of Medical Illustrations, Volume 8: Musculoskeletal System. CIBA-Geigy, Summit.
- ——. 2011. Atlas of Human Anatomy, 5th. Ed. Saunders, Philadelphia.
- Sasou, S., S. Nakamurak, and H. Kurihara. 1998. Suspensory ligament of Berry: its relationship to recurrent laryngeal nerve and anatomic examination of 24 autopsies. Head & Neck 20:695–698.
- Skandalakis, J. E., G. L. Colborn, T. A. Weidman, R. S. Foster, A. N. Kingsnorth, L. J. Skandalakis, N. P. Skandalakis, P. Mirilas (Editors). 2004. *Surgical Anatomy: The Embryologic And Anatomic Basis Of Modern Surgery*. McGraw-Hill, New York.
- Younes, N. A., and D. H. Badran. 2002. The cricothyroid space: a guide for successful thyroidectomy. Asian Journal of Surgery 25(3):226–231.

<u>Web</u>

- 1. Thyroid tumor: http://www.auntminnie.com/ScottWilliamsMD2/nucmed/Tumor/Thallium/Thallium.htm
- 2. Gray's Anatomy of the Human Body: http://www.bartleby.com/107/